How to Perform Percutaneous Balloon Aortic Valvuloplasty in Children?

Bharat Dalvi, MD
Glenmark Cardiac Centre
Mumbai

Agenda

- Indications
- Pre procedural evaluation
- Anesthesia
- Access
- Crossing the aortic valve
- Choice of the balloon
- Use of ventricular pacing
- Complications

Indications

- Symptomatic AS with a PPG of 50 mm Hg with normal LV function
- Presence of LV dysfunction
- Asymptomatic AS:
 - ST-T changes on ECG and transaortic gradient of > 60 mm (PPG)
 - PPG of > 50 mm Hg: competitive sports/pregnancy

Preprocedural Evaluation

- Clinical evaluation
- Hb, CBC
- ABG and S Electrolytes
- BUN, S Creatinine
- X-ray chest
- ECG
- Comprehensive Echo: Extremely essential

Echo

- Aortic valve morphology:
 - True unicommissural
 - Functional unicommissural
 - True bicommissural
 - Functional bicommissural (raphe)
 - Tricommissural
 - Dysplastic
- LV function

Echo

- Aortic annulus
 - Zoomed image
 - In systole
- Presence of AR
- Assessment of aortic root and ascending aorta
- Associated lesions (CoA, PDA)
- Helps you plan, prognosticate, contemplate problems and take necessary actions

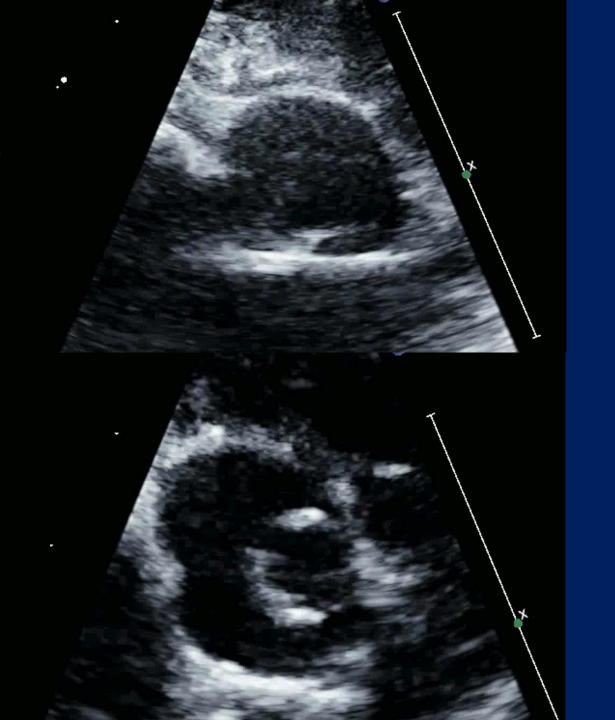

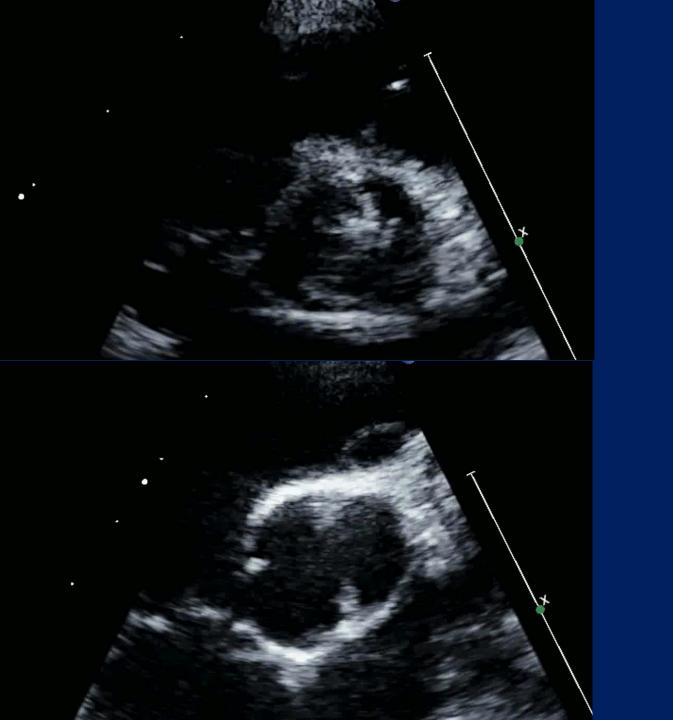

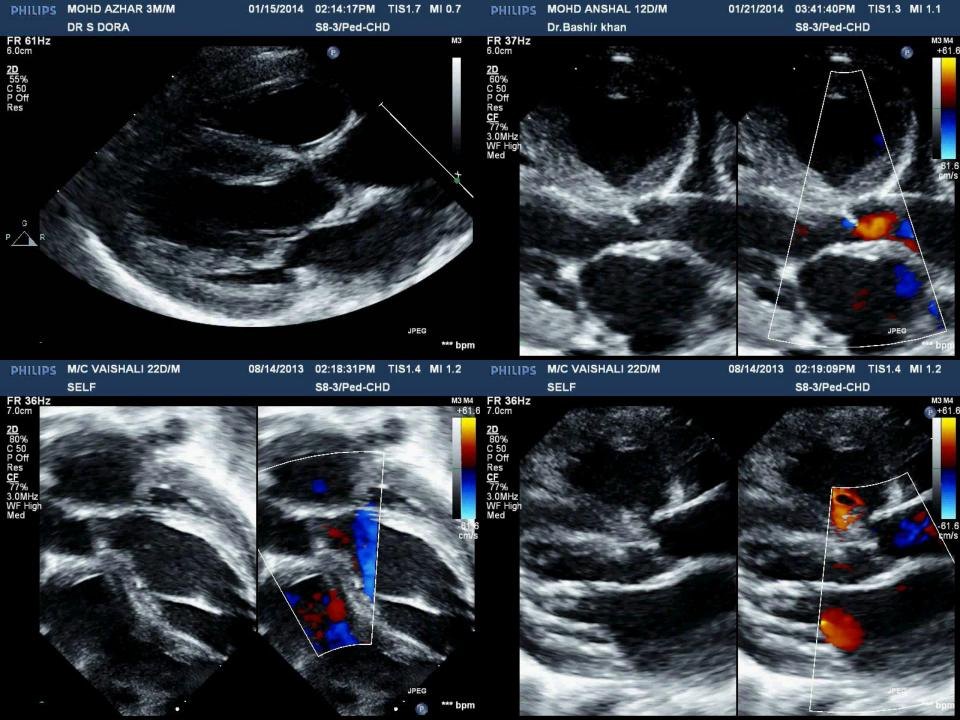

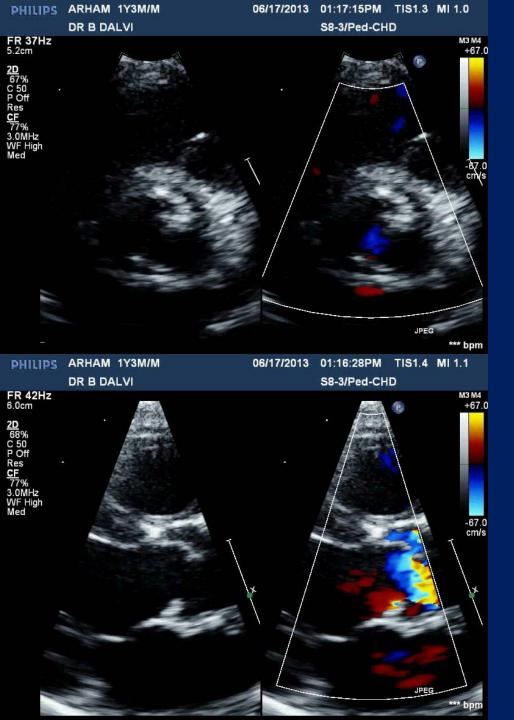

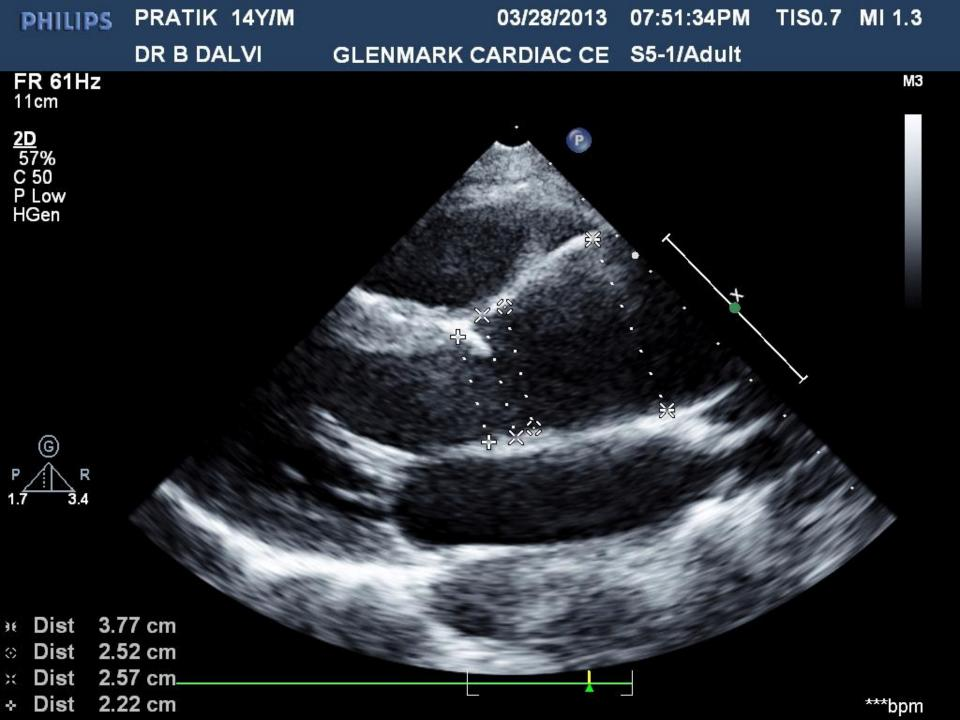

Anesthesia

• **GA**

• LA with sedation

Access

- Arterial:
 - Femoral
 - Axillary
 - Carotid
- Venous
 - Femoral
- Transapical

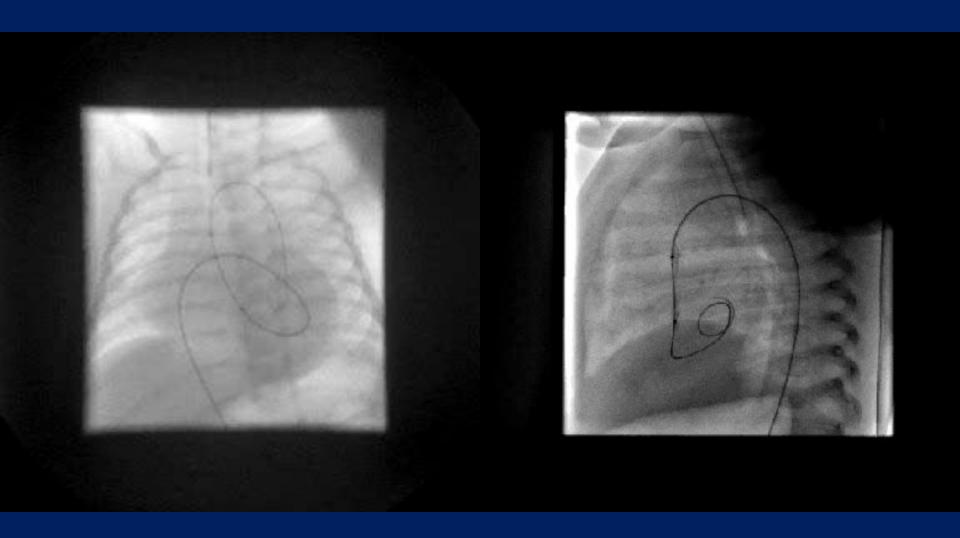

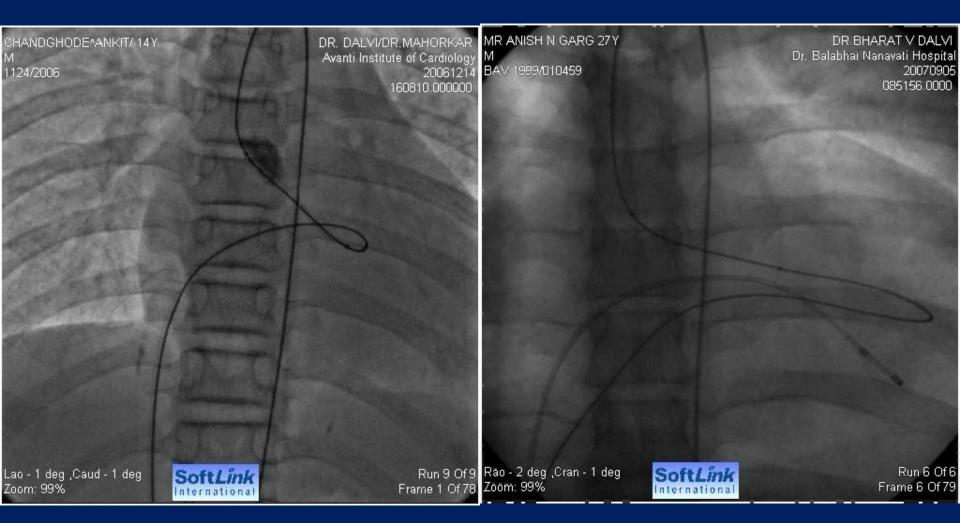

Crossing the aortic valve

Catheter: (R), AL 1 and 2, MP

- Wires:
 - —Straight tipped or angled
 - Glide or Teflon coated
 - -0.014, 0.025 or 0.035

Views: AP, lateral or LAO with caudal

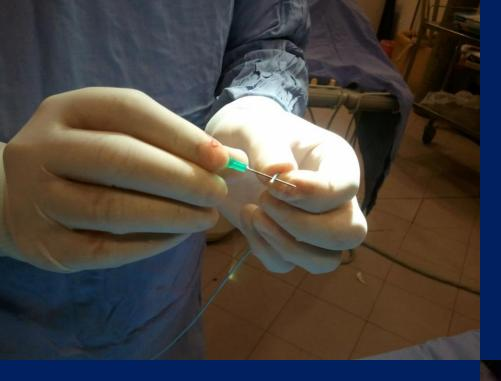

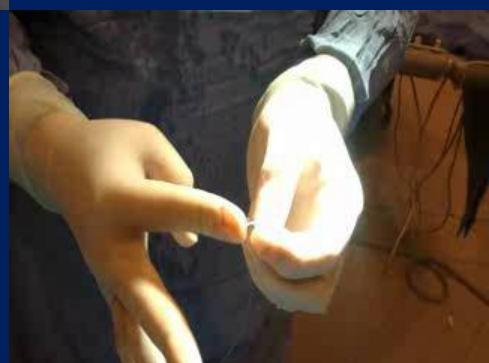

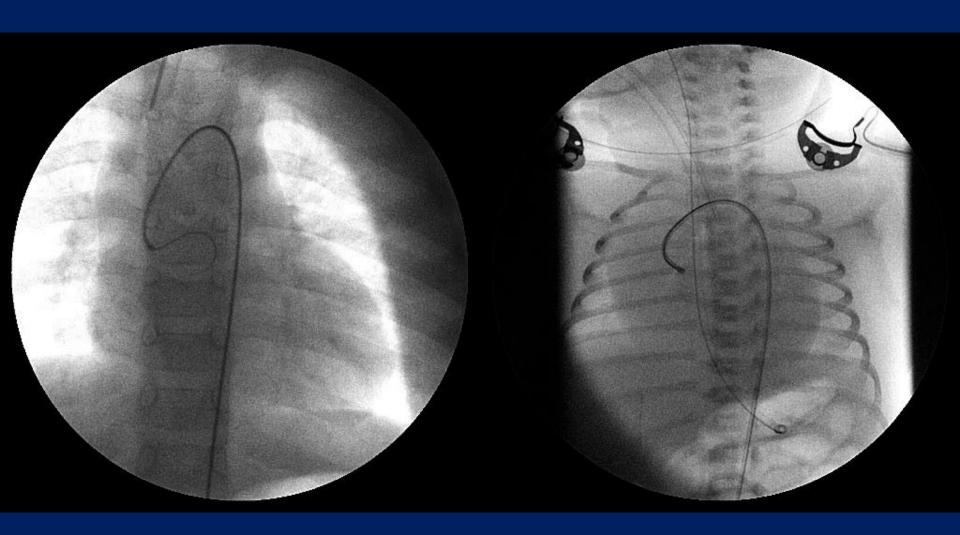

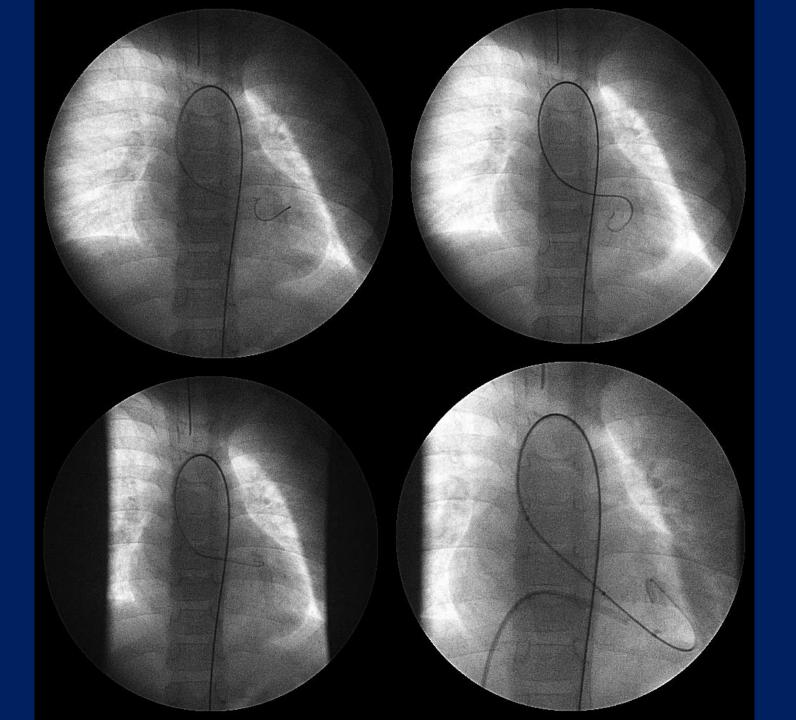

Choice of the balloon

- Diameter:
 - Start 90% of annulus size
 - **Almost** never to exceed 100%
- Length:
 - Newborns and infants 2-3 cm
 - Toddlers 3-4 cm
 - Adolescents 4-6 cm
- Single Vs Double

Use of ventricular pacing

Almost always

- Exception:
 - Newborns and small infants especially if you have
 3 or 4 cm long balloons
 - Severe LV dysfunction

Beware of VT or even VF!!!!!!

Complications

- Failure of the procedure
- Aortic regurgitation
- Ventricular arrhythmias
- Vascular issues
- Infective endocarditis

Failure of the procedure

- Not able to cross, not able to track the balloon: Almost never in the current era
- Dysplastic valve is the commonest cause
- Higher sized balloon upto 125%

Aortic regurgitation

- Commonest complication
- Trivial to mild is GOOD
- More than mild may have long term implications
- Oversizing of balloon Vs valve morphology
- "Ping pong" movement
- Most often very well tolerated acutely except cusp avulsion or pre-existing LV dysfunction

Ventricular arrhythmias

- Wire induced
- Ischemic in critical AS
- Rapid ventricular pacing induced

- Very poorly tolerated
- Non pardoning ventricles
- DC cardioversion
- Most often reversible

Vascular complications

- Newborns and small infants (< 2.5 kg)
- Femoral > axilary or carotid
- Accessing the artery
- Pressing the artery
- Adequacy of heparinization
- Size of the sheath
- Duration of the procedure

Conclusions

- BAV is the procedure of choice for significant AS in children and adolescents
- Palliative Additional procedure
- Very high success rate. Failure EXCEPTION
- Needs a meticulous planning Vascular access, crossing the valve, positioning the wire, choice of the balloon
- Finite complications Most often minor

Conclusions

NEVER, NEVER, NEVER

Take BAV casually

 Hypertrophied, scarred and dysfunctional LV is non pardoning – DOES NOT TOLERATE SMALLEST OF THE INSULT